Joint Diseases and Related Surgery

Jt Dis Relat Surg
2023;34(1):69-74

ORIGINAL ARTICLE

Determination of the safest level and screw length for the proximal locking screw in retrograde femoral nailing

Mahmud Aydin, MD[1], Serkan Surucu, MD[2], Mehmet Ersin, MD[1], Mehmet Ekinci, MD[1], Murat Yilmaz, MD[1]

[1]Department of Orthopedics and Traumatology, Haseki Training and Research Hospital, Istanbul, Türkiye
[2]Department of Orthopedics and Traumatology, Yale University School of Medicine, New Haven, United States

ABSTRACT

Objectives: This study aims to identify the most reliable level for the proximal locking screw in retrograde femoral nails and to investigate the preoperative detectability of the length of the proximal locking screw by radiological measurements.

Patients and methods: Between April 2020 and June 2021, a total of 50 patients (42 males, 8 females; mean age: 38.1±14.3 years; range, 18 to 60 years) who were suspected of vascular injury after gunshot or stab wounds and underwent lower extremity computed tomography angiography (CTA) from the local institution's database were included in the study. The distances of the femoral neurovascular structures (FNVS) and sciatic nerve (SN) to the femur were measured in the sections determined in the anteroposterior and medial-lateral planes. The anteroposterior length of the femur was measured in selected sections to estimate the appropriate length of the proximal locking screw.

Results: The level at which FNVS and SN were closest to the femur in the medial-lateral plane was inferior to lesser trochanter (LT) 1 cm. The mean AP femur length at the level of the LT was 36.3±2.8 mm, at the level of inferior to LT 1 cm was 34.1±2.8 mm, at the level of superior to LT 1 cm was 38.6±3.7 mm.

Conclusion: In retrograde femoral nailing, the safest level in terms of screw placement is 1 cm above the LT. Additionally, the optimal screw length is 40 mm at the level of the LT and 1 cm superior it, whereas it is 35 mm at the level of the LT and 1 cm inferior to it.

Keywords: Femoral neurovascular structure, lesser trochanter, locking screw, retrograde femoral nailing, sciatic nerve.

In femoral shaft fractures, intramedullary nailing is the gold-standard treatment approach, with a high union rate and low complication rate compared to alternative treatment methods.[1] Femoral nailing can be done with two different techniques: antegrade or retrograde.[2] Both techniques used in intramedullary femoral nailing have different surgical indications and advantages.[3] Ipsilateral acetabular fracture, multi-trauma, ipsilateral proximal femur fracture, floating knee, periprosthetic fracture, and bilateral femur fractures are among the conditions where retrograde femoral nailing is often preferred.[4,5]

One of the most technically difficult and dangerous steps in retrograde femoral nailing is proximal locking.[6] Although freehand locking is still the most prevalent way for proximal locking, several companies have developed magnetic locking devices for the proximal locking screw in their nails due to challenging situations during locking.[8,9] The proximal locking screw entry site in retrograde femoral nailing is extremely risky due to anatomical structures such as the femoral artery, vein, and nerve, as well as their branches.[6,10] Furthermore, the displacement of vascular and nerve systems as

Received: November 20, 2022
Accepted: December 10, 2022
Published online: January 14, 2023

Correspondence: Mahmud Aydın, MD. Haseki Eğitim ve Araştırma Hastanesi Ortopedi ve Travmatoloji Kliniği, 34265 Sultangazi, İstanbul, Türkiye.

E-mail: mahmut_aydn@windowslive.com

Citation: Aydin M, Surucu S, Ersin M, Ekinci M, Yilmaz M. Determination of the safest level and screw length for the proximal locking screw in retrograde femoral nailing. Jt Dis Relat Surg 2023;34(1):69-74. doi: 10.52312/jdrs.2023.949

©2023 All right reserved by the Turkish Joint Diseases Foundation

This is an open access article under the terms of the Creative Commons Attribution-NonCommercial License, which permits use, distribution and reproduction in any medium, provided the original work is properly cited and is not used for commercial purposes (http://creativecommons.org/licenses/by-nc/4.0/).

a result of trauma and associated fractures increases this risk.[11]

In the present study, we hypothesized that the neurovascularly safest level for placement of the proximal locking screw in retrograde femoral nailing would be proximal to the lesser trochanter (LT). We, therefore, aimed to identify the most reliable level for the risk of injury to neurovascular structures for proximal locking screw placement in retrograde femoral nails and to investigate the preoperative detectability of the length of the proximal locking screw by radiological measurements.

PATIENTS AND METHODS

This single-center, retrospective study was conducted at Haseki Training and Research Hospital, Department of Orthopedics and Traumatology between April 2020 and June 2021. A total of 50 patients (42 males, 8 females; mean age: 38.1±14.3 years; range, 18 to 60 years) who were suspected of vascular injury after gunshot or stab wounds and underwent lower extremity computed tomography angiography (CTA) from the local institution's database were included in the study. Patients with lower extremity trauma, previous fracture or deformity, and peripheral vascular disease were excluded from the study.

The CTA images of the lower extremities were analyzed by two orthopedic surgeons. The slices of CTA at the level of LT, 1 cm superior of LT, and 1 cm inferior of LT were the three sections were determined in the axial plane. The distances of the femoral neurovascular structures (femoral artery, vein, and nerve) and the sciatic nerve (SN) to the femur were measured in the determining sections in the anteroposterior (AP) (y-axis) and medial-lateral (x-axis) planes (Figure 1). In addition, the AP length of the femur was measured in the selected sections to predict the appropriate length of the proximal locking screw (Figure 2). All measurements were made with reference to the LT anatomy.

Two orthopedic surgeons who performed the measurements independently analyzed the compared images to determine the consistency of the data. The inter- and intra-observer reliability for radiographic measurements were assessed using intraclass correlation coefficients (ICC) calculated from three sets of repeat measurements on a subset of 50 radiographs, each at least one week apart for each observer. The following scores were used: ICC >0.80, excellent; 0.70-0.80, very good; 0.60-0.70, good; 0.40-0.60, fair; <0.40, poor. The ICCs for intra- and inter-observer reliability were >0.85 (range, 0.87 to 0.96) for all radiographic measurements.

Statistical analysis

Statistical analysis was performed using the IBM SPSS version 22.0 software (IBM Corp., Armonk, NY, USA). Descriptive data were expressed in mean ± standard deviation (SD), median (min-max)

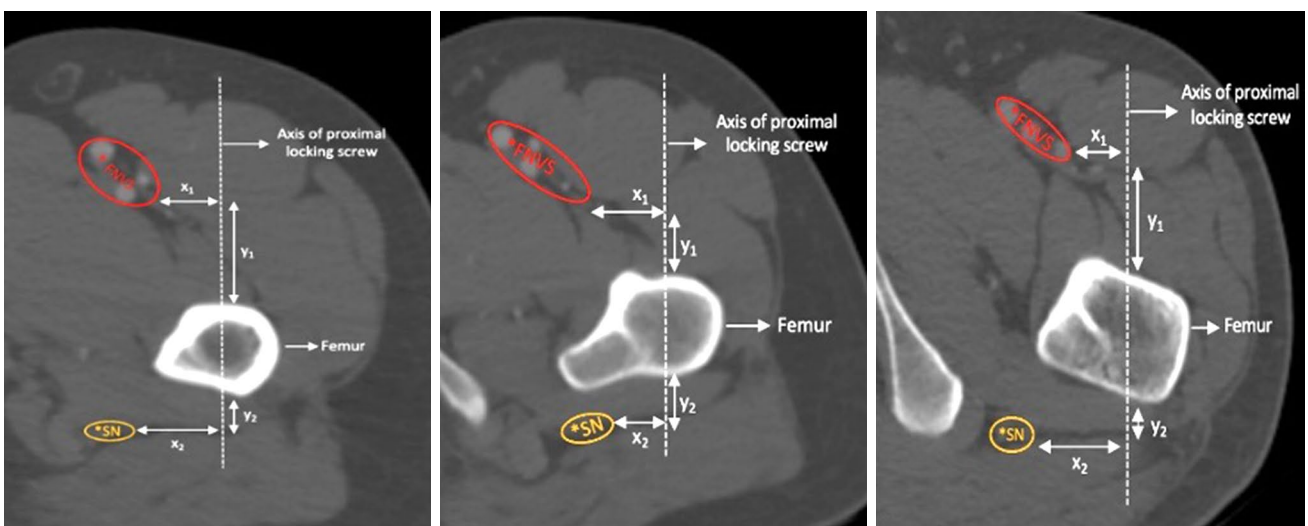


FIGURE 1. Distances of femoral neurovascular structures and sciatic nerve to the femur on computed tomography angiography axial sections.

* FNVS: femoral neurovascular structures; * SN: Sciatic nerve; x1: The distance of the FNVS to the femur in the x-axis; x2: The distance of the SN to the femur in the x-axis; y1: The distance of the FNVS to the femur in the y-axis; y2: The distance of the SN to the femur in the y-axis.

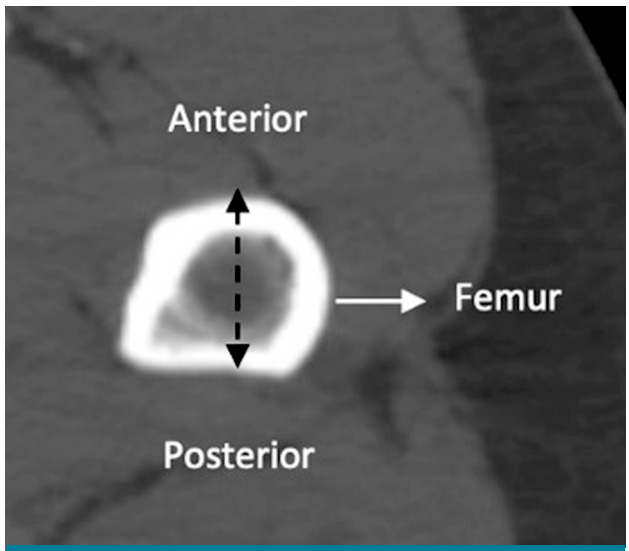


FIGURE 2. Measuring the anteroposterior length of the femur on computed tomography angiography axial sections.

or number and frequency, where applicable. The Kolmogorov-Smirnov test was used to confirm the normal distribution of the variables. One-way analysis of variance (ANOVA) was used to compare the continuous variables among the three groups, and the Tukey's multiple-comparison test was used for the post-hoc pairwise comparisons. A p value of <0.05 was considered statistically significant.

RESULTS

The right lower extremity was measured in 20 (40%) patients, while the left was measured in 30 (60%).

The mean distance of the femoral neurovascular structures to the femur in CTA axial sections taken from the level of the LT, 1 cm superior to LT and 1 cm inferior to LT, is summarized in Table I and Figure 3 according to the AP and medial-lateral planes. The mean distance of the SN to the femur

TABLE I
The mean distance of femoral neurovascular structures to femur relative to specified location

Location	FNVS-femur (mm) (M-L plane) Mean±SD	FNVS-femur (mm) (AP plane) Mean±SD	p
1 cm inferior to lesser trochanter	27.1±7.8	29.7±9.4	
Lesser trochanter	29.5±7.5	33.6±9.3	0.005
1 cm superior to lesser trochanter	32.2±7.7	37.3±8.4	

FNVS: Femoral neurovascular structures; M-L: Medial lateral; AP: Anteroposterior; SD: Standard deviation.

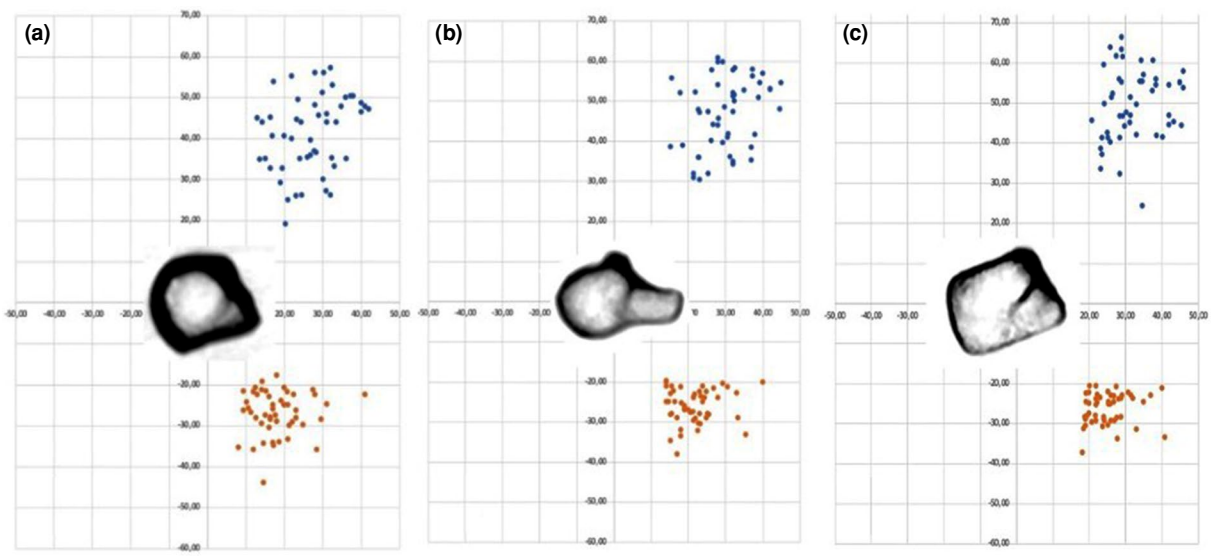


FIGURE 3. The location of the FNVS and the sciatic nerve and their distance from the femoral cortex at three different levels. **(a)** Location of the FNVS and sciatic nerve and their distance from the femoral cortex 1 cm inferior to the LT. **(b)** The location of the FNVS and the sciatic nerve and their distance from the femoral cortex at the level of the LT. **(c)** Location of the FNVS and sciatic nerve and their distance from the femoral cortex 1 cm superior to the LT.
FNVS: Femoral neurovascular structures; LT: Lesser trochanter.

TABLE II
The mean distance of the sciatic nerve to femur relative to specified location

Location	SN-femur (mm) (M-L plane) Mean±SD	SN-femur (mm) (AP plane) Mean±SD	*p*
1 cm inferior to lesser trochanter	18.2±6.4	15.0±5.3	
Lesser trochanter	21.4±6.1	13.4±4.5	<0.001
1 cm superior to lesser trochanter	24.1±6.4	10.1±4.0	

FNVS: Femoral neurovascular structures; M-L: Medial lateral; AP-: Anteroposterior; SD: Standard deviation.

TABLE III
The mean anteroposterior length of femur relative to distance from LT

Location	Mean±SD	*p*
Mean AP length 1 cm inferior to LT (mm)	33.8±2.0	
Mean AP length at LT (mm)	36.0±2.2	<0.001
Mean AP length 1 cm superior to LT (mm)	38.3±2.5	

AP: Anteroposterior; LT: Lesser trochanter; SD: Standard deviation.

in CTA axial sections taken from the level of the LT, 1 cm superior to LT and 1 cm inferior to LT, is summarized in Table II and Figure 3 according to the AP and medial-lateral planes. The mean AP femur length at the level of the LT was 36.3±2.8 mm. The mean AP femur length was 34.1±2.8 mm inferior to LT 1 cm. The mean AP femur length was 38.6±3.7 mm superior to LT 1 cm (Table III).

DISCUSSION

The proximal locking step is one of the most technically difficult and dangerous steps in retrograde femoral nailing. In our study, we found that the safest level close to the LT was 1 cm superior to the LT in terms of distance from the neurovascular structures, and the most dangerous level was 1 cm inferior to the LT level.[12] In addition, as a result of this study, a proximal locking screw length of 35 mm 1 cm inferior the LT and 40 mm at the LT and superior 1 cm level might be adequate for all patients.

Several studies have been published in the literature to make this process more reliable and easier.[6,13-17] In a study analyzing the level at which the nail should terminate in terms of biomechanics in retrograde femoral nailing, Tejwani et al.[13] reported that the ideal level at which the nail should end should be LT or superior to the LT. The level at which the nail ends proximally is important to prevent subtrochanteric stress fractures. Riina et al.,[6] on the other hand, compared the level of the proximal locking screw based on the distance to the neurovascular structures and reported in their cadaver study that the LT and superior were safe in terms of femoral neurovascular structures (FNVS), while 4 cm inferior to the LT was dangerous. Consistent with the literature, we found that the safest level close to the LT was 1 cm superior to the LT in terms of distance from the neurovascular structures, and the most dangerous level was 1 cm inferior to the LT level.

We found no neurovascular structure in the anterior or posterior femur in all three sections of our measurements. In this regard, although it appears to be safe in terms of neurovascular injury at all three levels, vascular damage during proximal locking screw administration is striking in many case reports, according to the literature.[13-15] To provide information about this, one reason for the vascular damage was that the drill penetrated medially over the femur and caused vascular damage. In addition, it is not only from direct penetration, but also that the drill bit encircles the muscles, creating an avulsion injury in the vessels.[16]

The main danger in injuries that occur during proximal locking screw application is that the locking is closed through a small incision and the resulting vascular injury is not noticed in the first place. In the literature, vascular damage after these injuries is noticed after low postoperative hemoglobin levels or swelling in the thigh.[15,16] In addition, when surgical procedure and trauma are considered in patients with femoral fractures, a low postoperative complete blood count brings an additional pathology to mind, causing a delay in diagnosis and unnecessary investigations. It has been reported in the literature that injuries

accompanying a femoral fracture, such as acetabulum fracture, may cause displacement of neurovascular structures and, therefore, these structures may be damaged during the application of the proximal locking screw.[11]

We attempted to identify the utility of a standard length for the proximal locking screw based on the level to be used in the study. A radiological study on this subject revealed that the length of the proximal locking screw could be applied as 35 to 40 mm without the necessity to measure it during surgery.[17] Unlike this study, we established that a proximal locking screw length of 35 mm 1 cm inferior to the LT and 40 mm at the LT and superior 1 cm level may be adequate for all patients as a result of our study. The screw length can be calculated without the use of length measuring in this method. There are two advantages to this. Shortened operation time and less fluoroscopy use.

The main limitations to this study is that it has a single-center design and the majority of the patients were male.

In conclusion, in retrograde femoral nailing, the safest level for the proximal locking screw is 1 cm superior to the LT, and 1 cm inferior the LT is dangerous for neurovascular structures and should be avoided, if feasible. Additionally, the optimal screw length is 40 mm at the level of the LT and 1 cm superior it, whereas it is 35 mm at the level of the LT and 1 cm inferior to it.

Ethics Committee Approval: The study protocol was approved by the University of Health Sciences, Haseki Training and Research Hospital Institutional Approval (date: 16.12.2021, no: 323). The study was conducted in accordance with the principles of the Declaration of Helsinki.

Patient Consent for Publication: A written informed consent was obtained from each patient.

Data Sharing Statement: The data that support the findings of this study are available from the corresponding author upon reasonable request.

Author Contributions: Idea/concept: M.A., S.S.; Design: M.A., M.ER.; Data collection/processing: M.ER., M.EK.; Analysis/interpretation: M.EK., S.S.; Literature review: M.Y., M.ER., Drafting/writing: M.A., M.Y.; Critical review: M.A., M.Y.

Conflict of Interest: The authors declared no conflicts of interest with respect to the authorship and/or publication of this article.

Funding: The authors received no financial support for the research and/or authorship of this article.

REFERENCES

1. Davut S, Doğramacı Y. Endoscopy-assisted distal locking of an intramedullary nail: A new experimental technique to reduce radiation exposure during distal locking of the intramedullary nails. Jt Dis Relat Surg 2021;32:642-8. doi: 10.52312/jdrs.2021.297.
2. Ricci WM, Bellabarba C, Evanoff B, Herscovici D, DiPasquale T, Sanders R. Retrograde versus antegrade nailing of femoral shaft fractures. J Orthop Trauma 2001;15:161-9. doi: 10.1097/00005131-200103000-00003.
3. Ostrum RF, Agarwal A, Lakatos R, Poka A. Prospective comparison of retrograde and antegrade femoral intramedullary nailing. J Orthop Trauma 2000;14:496-501. doi: 10.1097/00005131-200009000-00006.
4. Sanders R, Koval KJ, DiPasquale T, Helfe DL, Frankle M. Retrograde reamed femoral nailing. J Orthop Trauma 2014;28 Suppl 8:S15-24. doi: 10.1097/01.bot.0000452786.80923.a7.
5. Gregory P, DiCicco J, Karpik K, DiPasquale T, Herscovici D, Sanders R. Ipsilateral fractures of the femur and tibia: Treatment with retrograde femoral nailing and unreamed tibial nailing. J Orthop Trauma 1996;10:309-16. doi: 10.1097/00005131-199607000-00004.
6. Riina J, Tornetta P 3rd, Ritter C, Geller J. Neurologic and vascular structures at risk during anterior-posterior locking of retrograde femoral nails. J Orthop Trauma 1998;12:379-81. doi: 10.1097/00005131-199808000-00002.
7. Kelley SS, Bonar S, Hussamy OD, Morrison JA. A simple technique for insertion of distal screws into interlocking nails. J Orthop Trauma 1995;9:227-30. doi: 10.1097/00005131-199506000-00008.
8. Langfitt MK, Halvorson JJ, Scott AT, Smith BP, Russell GB, Jinnah RH, et al. Distal locking using an electromagnetic field-guided computer-based real-time system for orthopaedic trauma patients. J Orthop Trauma 2013;27:367-72. doi: 10.1097/BOT.0b013e31828c2ad1.
9. Antonini G, Stuflesser W, Crippa C, Touloupakis G. A distal-lock electromagnetic targeting device for intramedullary nailing: Suggestions and clinical experience. Chin J Traumatol 2016;19:358-61. doi: 10.1016/j.cjtee.2016.06.010.
10. Shuler FD, Busam M, Beimesch CF, Block JJ. Retrograde femoral nailing: Computed tomography angiogram demonstrates no relative safe zone for prevention of small diameter arterial vascular injury during proximal anteroposterior interlocking. J Trauma 2010;69:E42-5. doi: 10.1097/TA.0b013e3181ca0624.
11. Brown GA, Firoozbakhsh K, Summa CD. Potential of increased risk of neurovascular injury using proximal interlocking screws of retrograde femoral nails in patients with acetabular fractures. J Orthop Trauma 2001;15:433-7. doi: 10.1097/00005131-200108000-00009.
12. Atik OŞ. Which articles do the editors prefer to publish? Jt Dis Relat Surg 2022;33:1-2. doi: 10.52312/jdrs.2022.57903.
13. Tejwani NC, Park S, Iesaka K, Kummer F. The effect of locked distal screws in retrograde nailing of osteoporotic distal femur fractures: A laboratory study using cadaver femurs. J Orthop Trauma 2005;19:380-3. doi: 10.1097/01.bot.0000155312.12510.bd.
14. Handolin L, Pajarinen J, Tulikoura I. Injury to the deep femoral artery during proximal locking of a distal femoral nail--a report of 2 cases. Acta Orthop Scand 2003;74:111-3. doi: 10.1080/00016470310013789.
15. Barnes CJ, Higgins LD. Vascular compromise after insertion of a retrograde femoral nail: Case report and

review of the literature. J Orthop Trauma 2002;16:201-4. doi: 10.1097/00005131-200203000-00011.

16. Coupe KJ, Beaver RL. Arterial injury during retrograde femoral nailing: A case report of injury to a branch of the profunda femoris artery. J Orthop Trauma 2001;15:140-3. doi: 10.1097/00005131-200102000-00013.
17. Collinge CA, Koerner JD, Yoon RS, Beltran MJ, Liporace FA. Is there an optimal proximal locking screw length in retrograde intramedullary femoral nailing? Can we stop measuring for these screws? J Orthop Trauma 2015;29:e421-4. doi: 10.1097/BOT.0000000000000353.